

Patient: 64 years, transplant vasculopathy



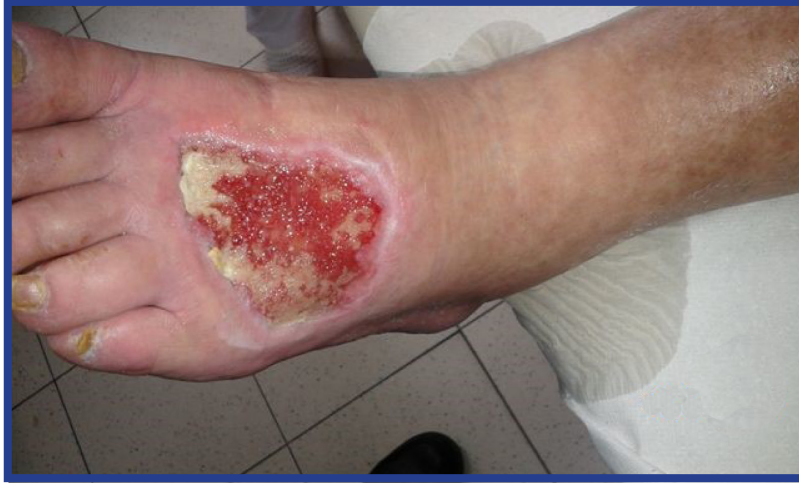

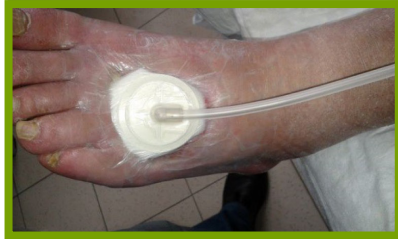

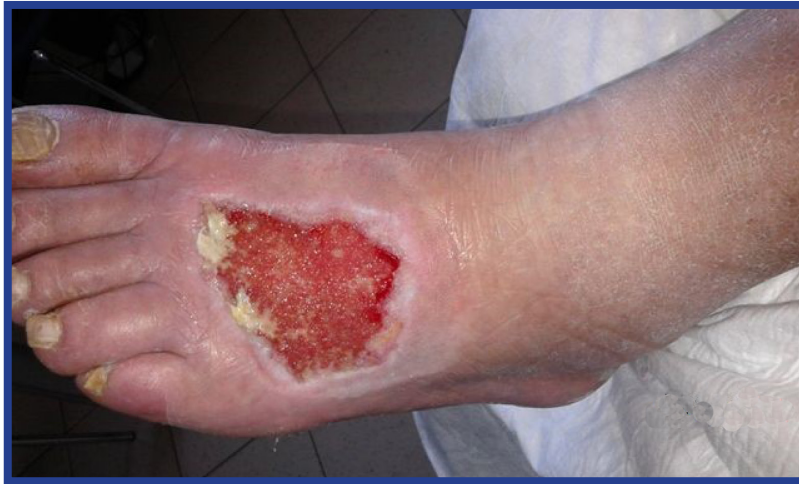

Result after 3 days of treatment with
MOMOSAN® white
in connection with (The.s.is.) –
non-motorised NPWT system

MOMOSAN®
in connection with NPWT

Application report