

Patient: 62 years, scleroderma



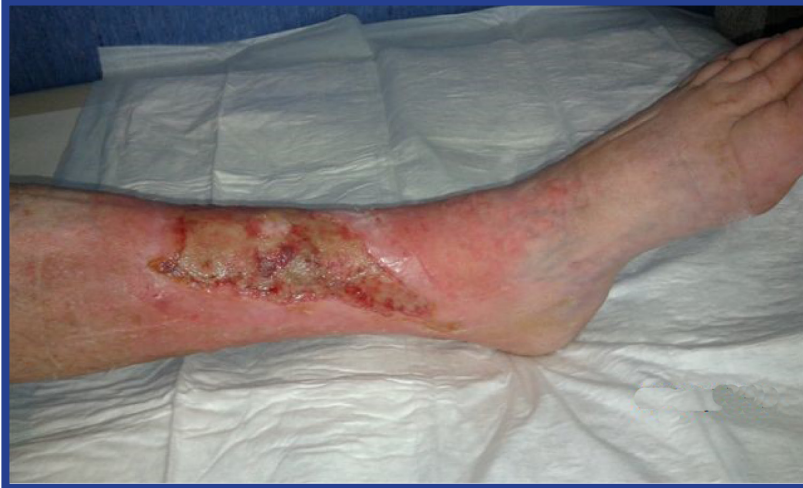

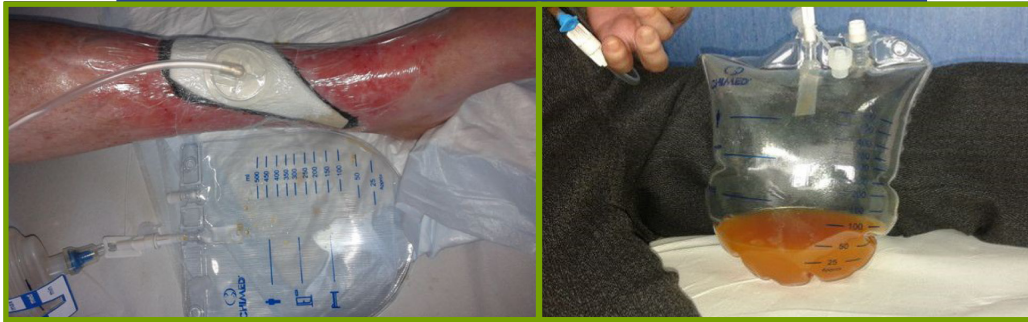

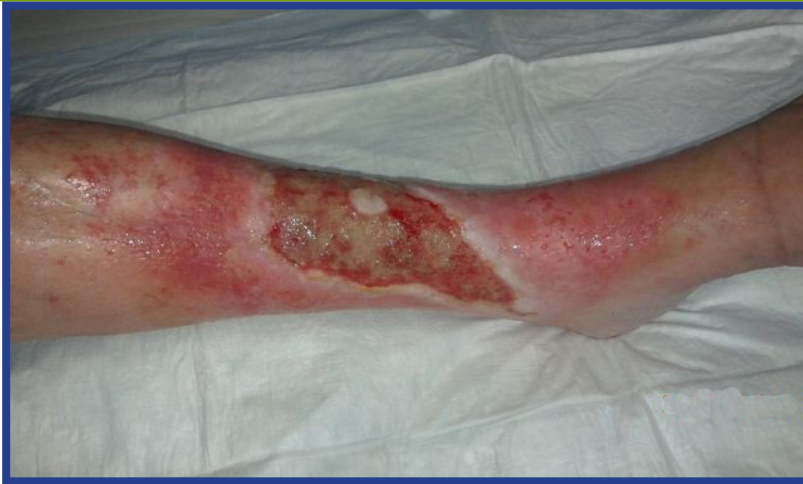

Result after 3 days of treatment with MOMOSAN® black and MOMOSAN® white in connection with (The.s.is.) – non-motorised NPWT system

MOMOSAN®
in connection with NPWT

Application report

scleroderma

Patient:

