

Patient: 78 years old, admitted to hospital

Diagnosis: Epidermolysis bullosa (Genetic skin disorders)

Treatment: mechanical debridement with tweezers and scalpel
Afterwards, additional use of Momosan black directly to the wound to achieve a mechanical debridement stimulation. Applying a bandage of Momosan white and additional using a textile bandage under a slight tension on top.



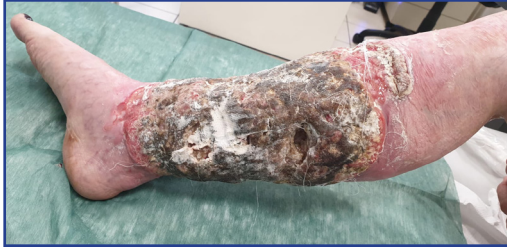

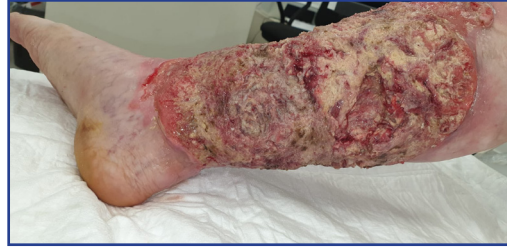

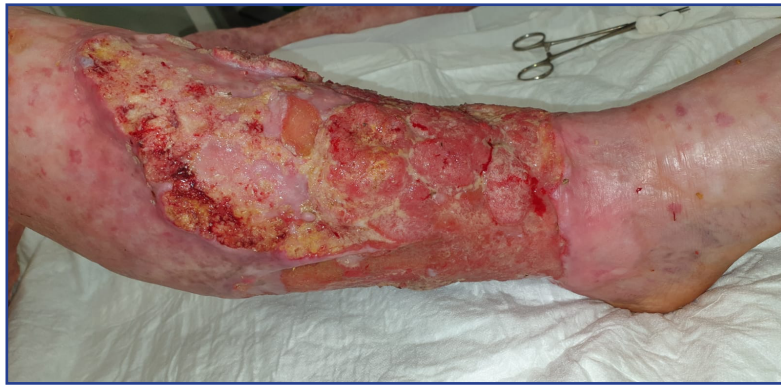

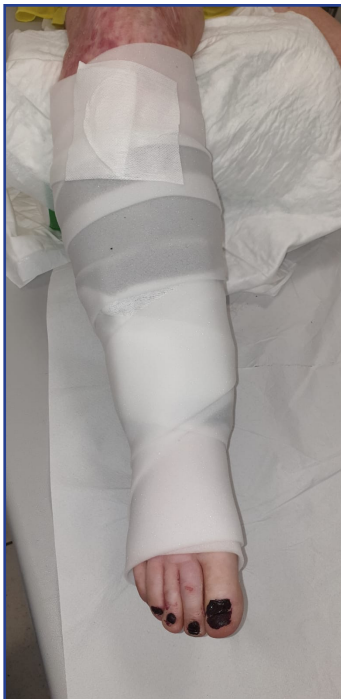

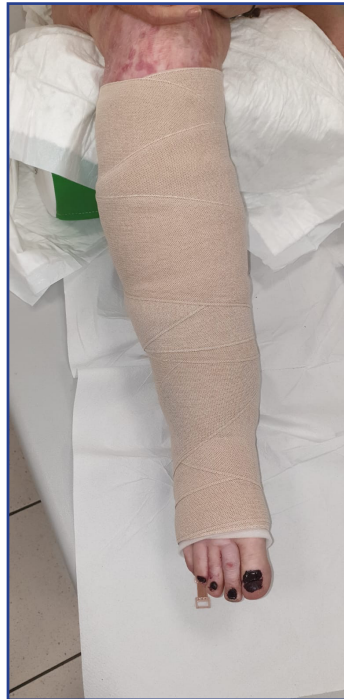

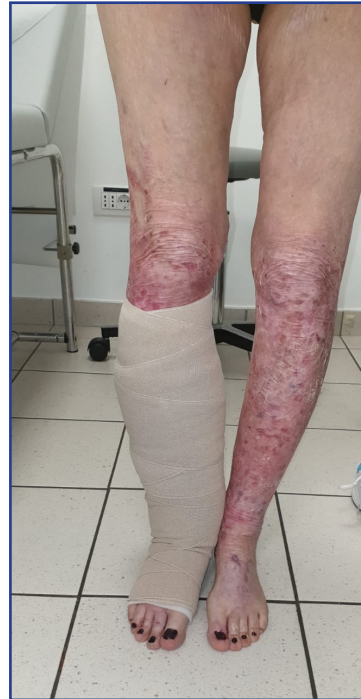

Patient: Epidermolysis bullosa

MOMOSAN®

Application report